



Child's Dream Foundation

Improving health and education for sustainable development

info@childsdream.org E
www.childsdream.org W
+66 (0) 53 201 811 P
+66 (0) 53 201 812 F

2024年 中期報告書

関連プログラム

小児医療基金Children's Medical Fund (CMF)

このプログラムは、深刻な先天性欠損症と診断されたミャンマーとラオスの0～12歳の子供たちを対象に救命手術と医療の提供を行います。

活動実施者

Child's Dream Foundation
238/3 Wualai Road
T. Haiya, A. Muang
Chiang Mai 50100, Thailand

www.childsdream.org | info@childsdream.org

Contents

Page

Executive Summary	1
1. Why We Do It	2
2. Updates	
o Output analysis	2
o Operational Updates	5
o Outcome analysis	6
3. Financials	8
4. Case Highlights	8
i) Attachments	9

Vision

教育と権利を与えられた人々は、責任をもって次世代にとって公正・公平で健全な社会を形成し維持していくことができます

Mission

私たちは、不平等な影響を受けているメコン地域の子供や若者たちが、健康的に成長し、質の高い教育とより良い雇用機会を得ることができるようにすることを目的としています。私たちのすべての取り組みは、彼らが社会で平等で活動的なメンバーとして権利を与えられ、自分で選択した生活を送れるようにするだけでなく、変化を導く責任あるリーダーになる可能性も生み出します。

エグゼクティブ・サマリー

本レポートでは、2024年1月1日から6月30日までの小児医療基金（CMF）の最新情報を掲載しています。

報告期間中に、合計111件の症例（患者数111名）を受け入れました。132件の症例が終了し、うち86%が正常に治療されました。その結果、114名の命が救われました。

全てのプログラムは予定通りに進行しています。また、ラオスでの需要の高まりをうけて、新たにプログラムコーディネーターが新たなメンバーに加わりました。

CMFが直接取り組む持続可能な開発目標（SDGs）



Child's Dreamが直接取り組む戦略目標



1. 私たちがサポートする理由：乳幼児死亡率と長期的な障害の軽減

CMFは、2030年に向けた国連の持続可能な開発目標(SDGs)、特に「目標3：すべての年齢層の健康な生活を確保し、福祉を促進すること」をサポートするため、2006年の設立以来、乳幼児や子供に救命手術や医療提供を行っております。

先天性疾患は乳幼児死亡の主な原因の1つであるため、医療サービスの推進ではその治療を優先しています。通常、外科的処置は費用が高額かつ複雑であるため、家族のだれもが手術はおろか必要な薬を買う余裕がありません。さらに、患者の多くがミャンマーから来ていますが、軍事政権による医療崩壊の危機でさらなる障害に直面しています。医療従事者達が軍事政権に反発しボイコットを起こしており、また利用できる医療ケアは高額となっているのです。

医療ケアを必要としている患者は心臓疾患、肛門直腸奇形、神経管欠損と診断された0～12歳の子供たちです。経済的支援や質の高い医療提供がなければ、これらの子供たちのほとんどは早期に命を落とすか、障害によって不自由になり学校に通うことができず、貧困の連鎖が続いてしまうことになります。

2. 更新情報：2024年1月～6月

評価グラフ

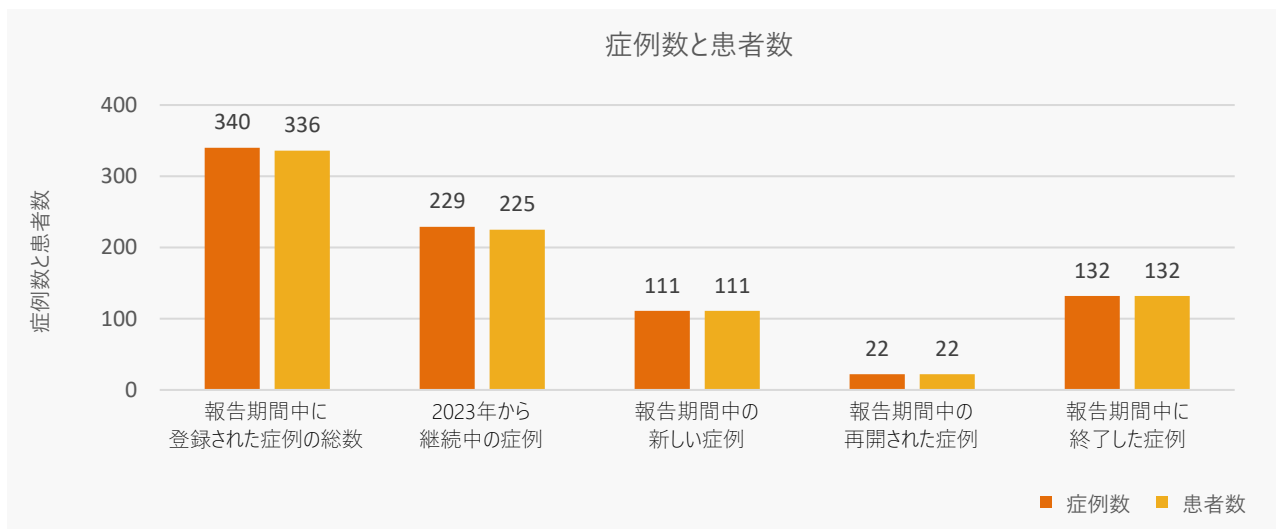

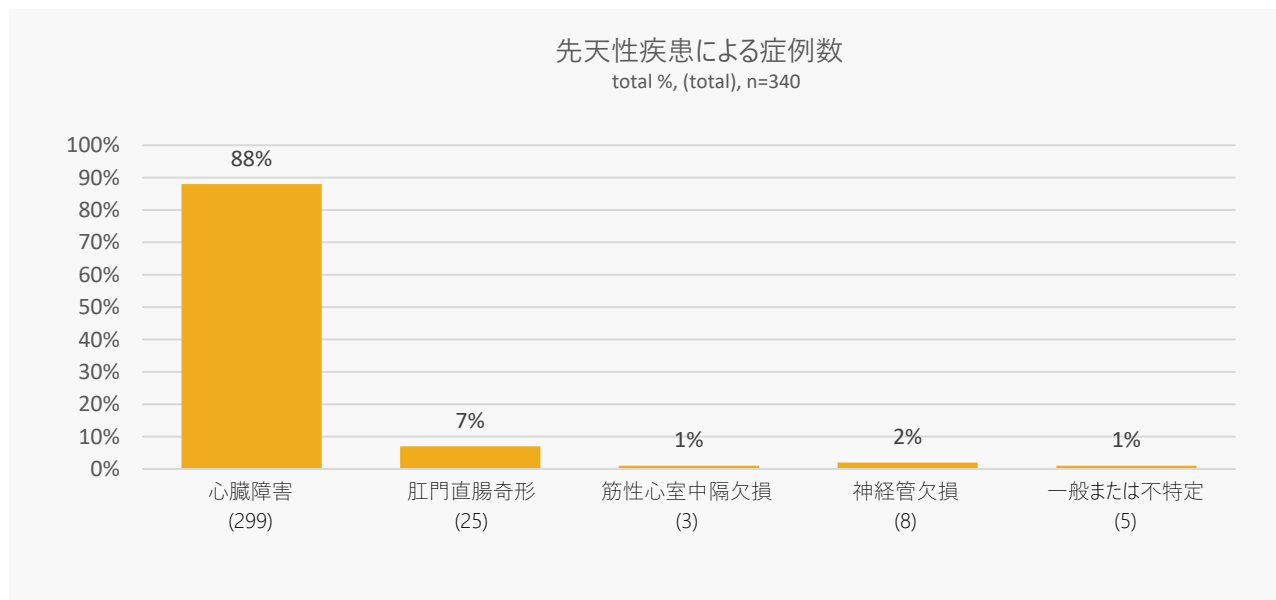

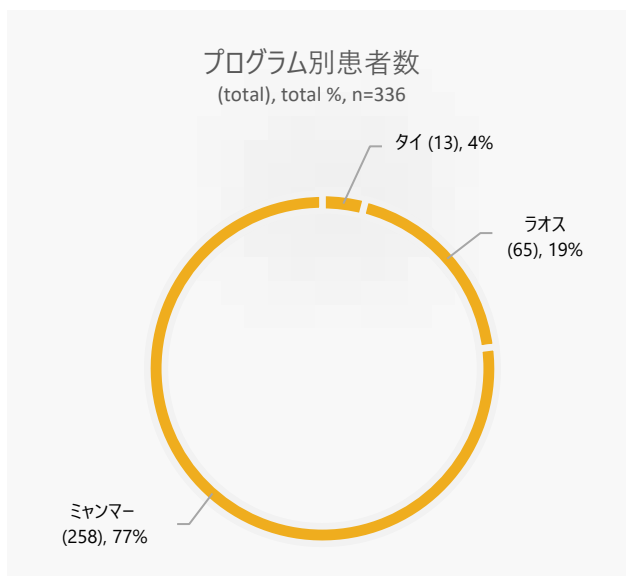

報告期間中の出身地別患者数



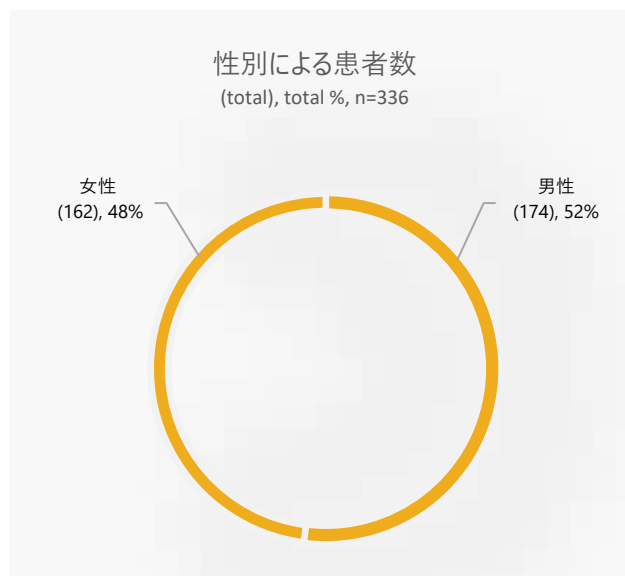

報告期間中の性別による患者数



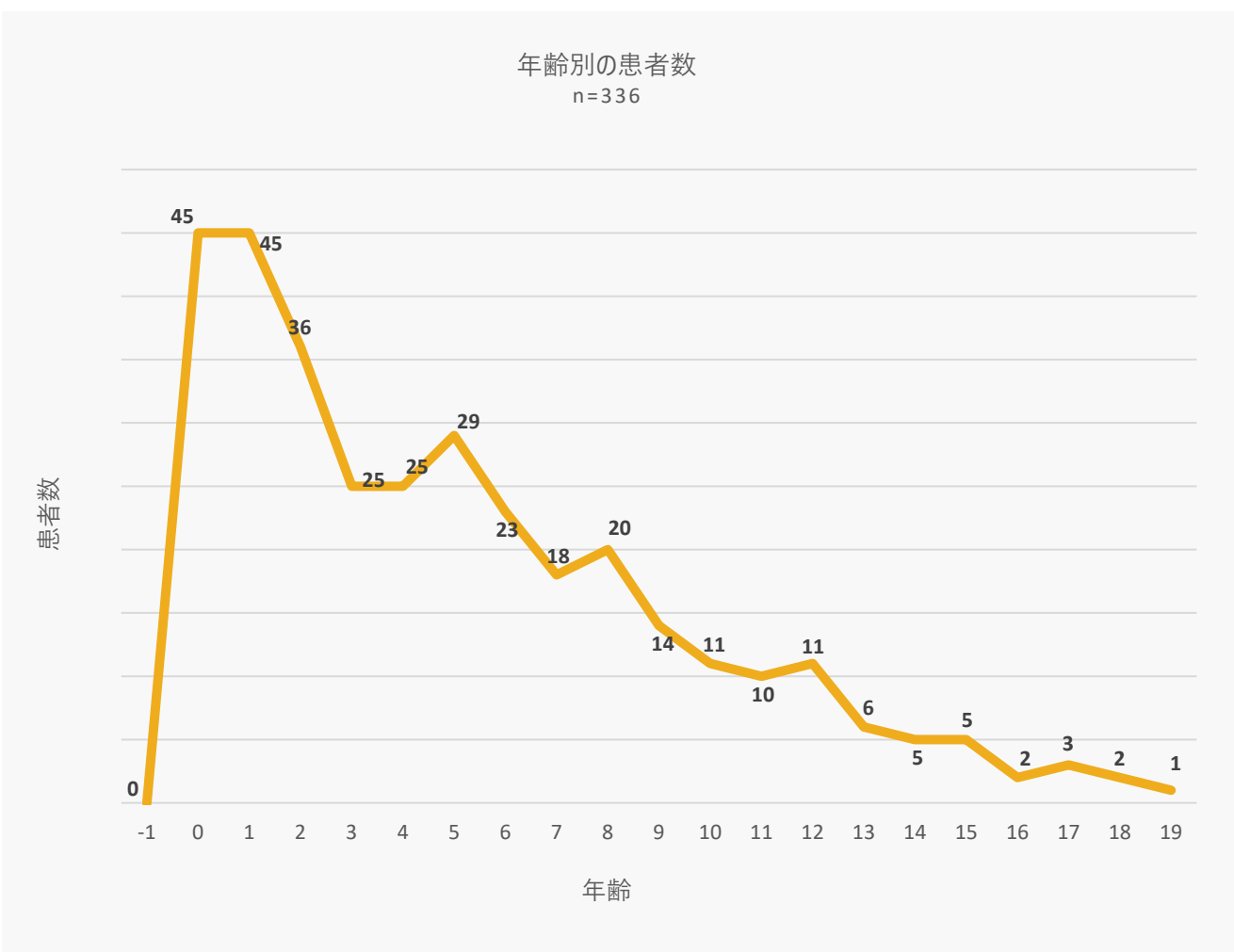

種類別の心臓疾患の症例数
(total), total %, n=299



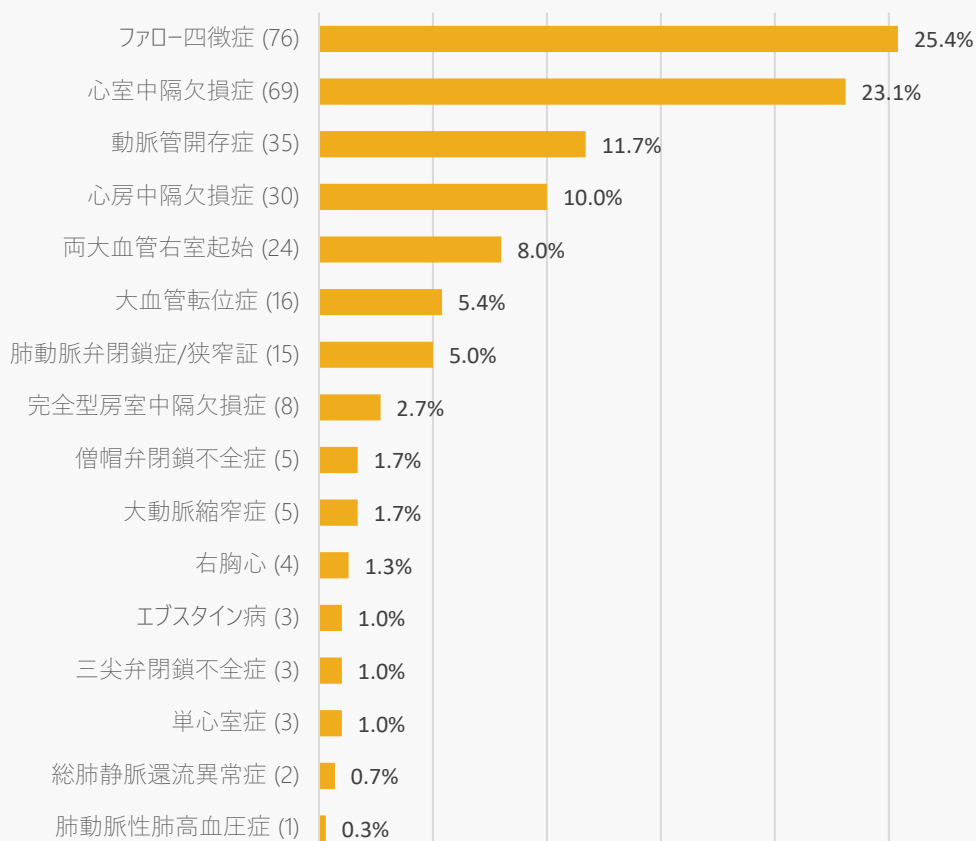

原因別の併存疾患のある症例数
(total), total %, n=36



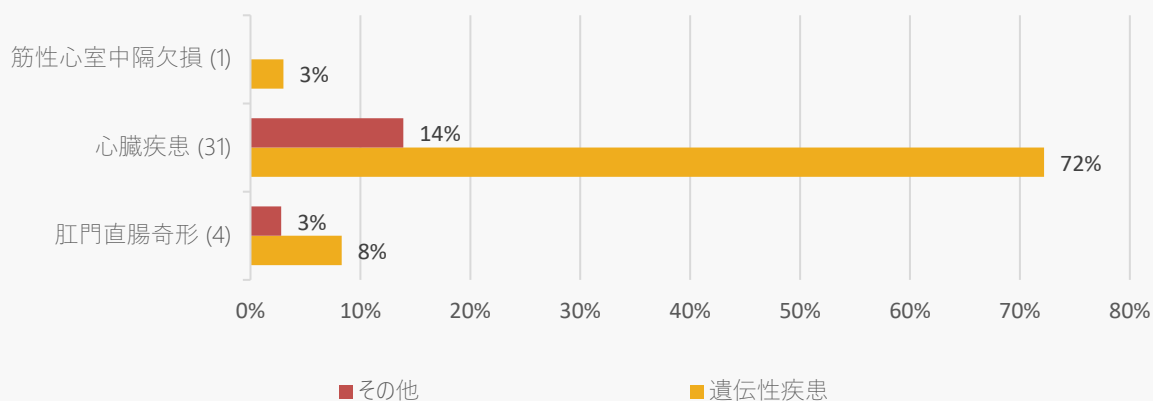

終了した症例に提供された治療

n=169



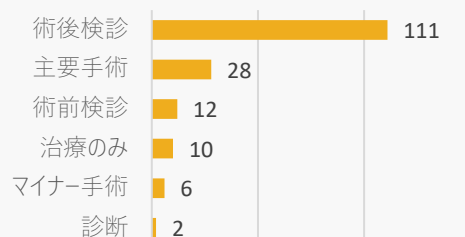

継続中の症例に提供された治療

n=340



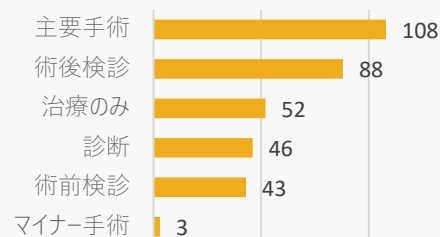

主な活動 - 2024年1月～12月

- 今年度、本プログラムはこれまでのところ中断することなく予定通り実行しています。
- 1月にCMFはパートナーと協力してメーソート病院で2日間のアウトリーチクリニックを実施し、44件の新規症例を受け入れました。このうち23名の患者がパートナー病院で無事に手術を受け、残りの患者は道路の破損、雨季、農作業の都合、その他の理由によりタイへ移動できませんでした。
- 6月には、ラオス・フレンズ子ども病院（LFHC）で2日間のアウトリーチクリニックが開催されました。
 - このクリニックから37名の患者がタイで心臓手術が必要であることが判明しました。
 - さらに、2023年のアウトリーチクリニックからの39名の患者がすでにタイで無事に手術を受けており、このようなクリニックの重要性が示されています。
- タイ小児循環器学会は、患者をCMFに紹介することに関心を示しており、10月にはタイ北部の2つの病院でのアウトリーチクリニックに参加するよう招待されました。これにより、医療支援が必要な患者の数が増える予想しています。
- 2023年にラオスの都市、ルアンパバーンにプロジェクトオフィスを開設して以来、ラオスからの患者が増加すると予想されるため、現地での介入とアウトリーチ活動を監督するプログラムコーディネーターを新たに1名迎えました。これにより、ラオスでの患者治療の数が増えるだけでなく、より効率的に作業を進めることができるようになります。



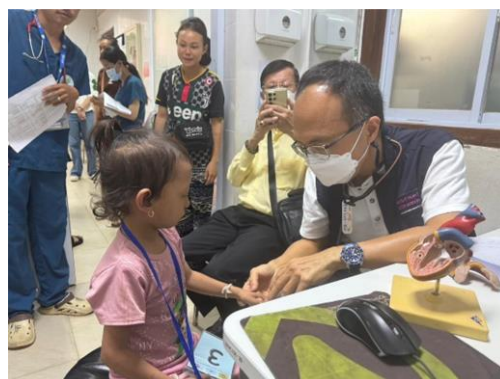

6月には、ラオス・フレンズ子ども病院（LFHC）で2日間のアウトリーチクリニックを実施しました。

評価グラフ





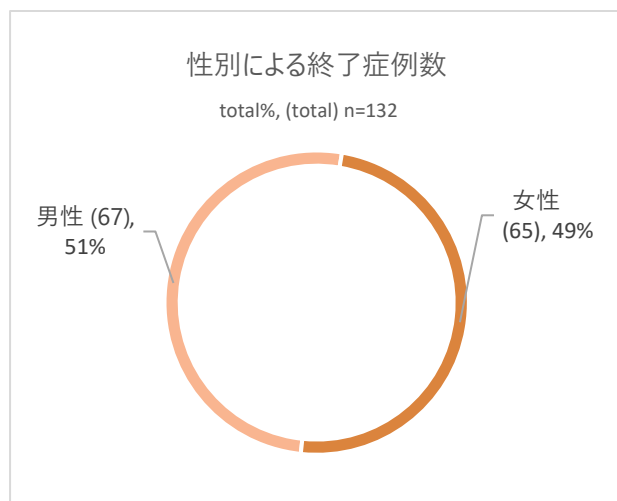

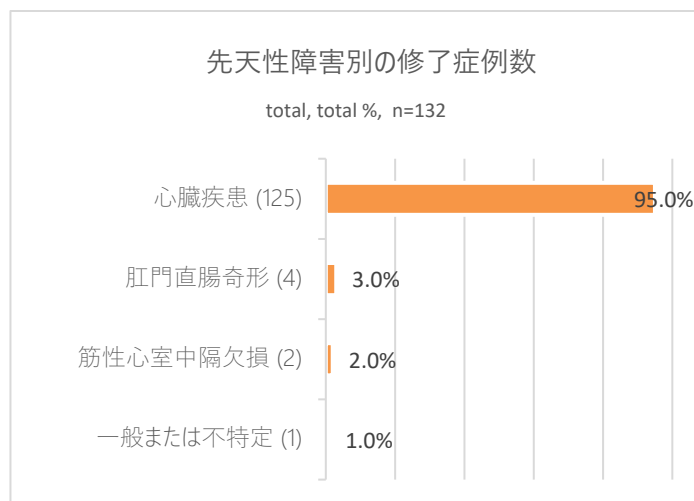

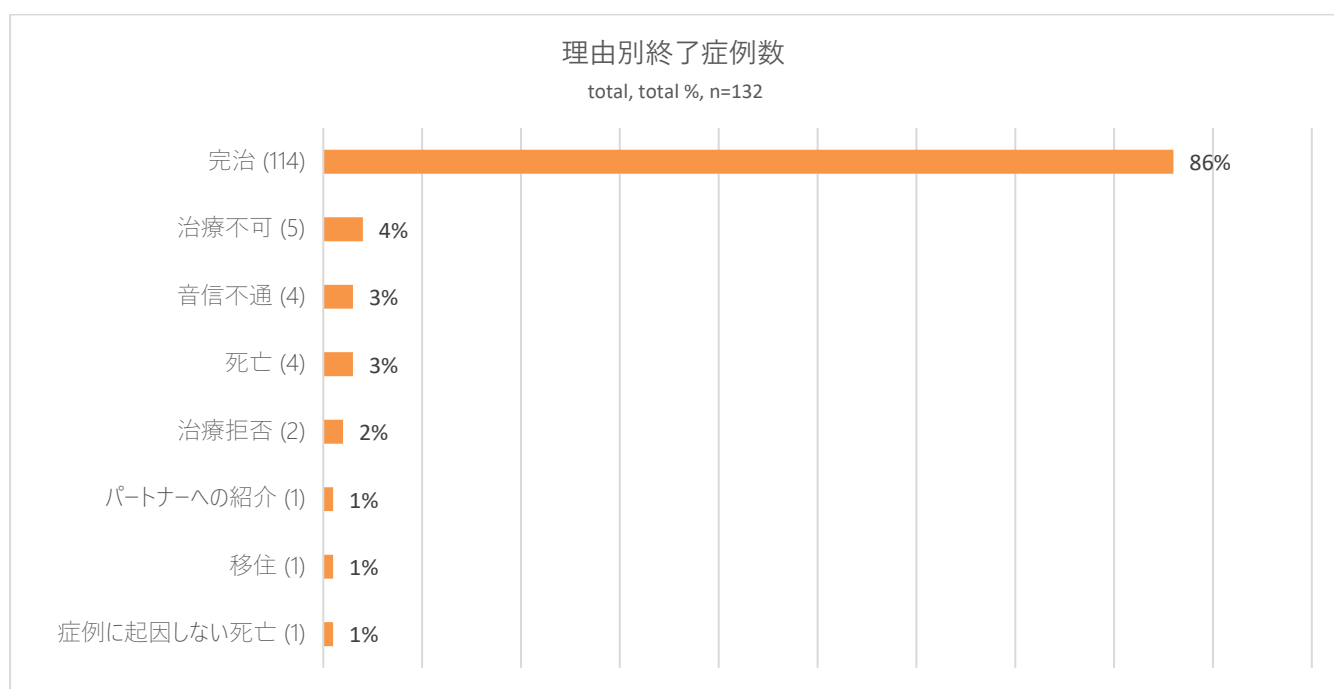

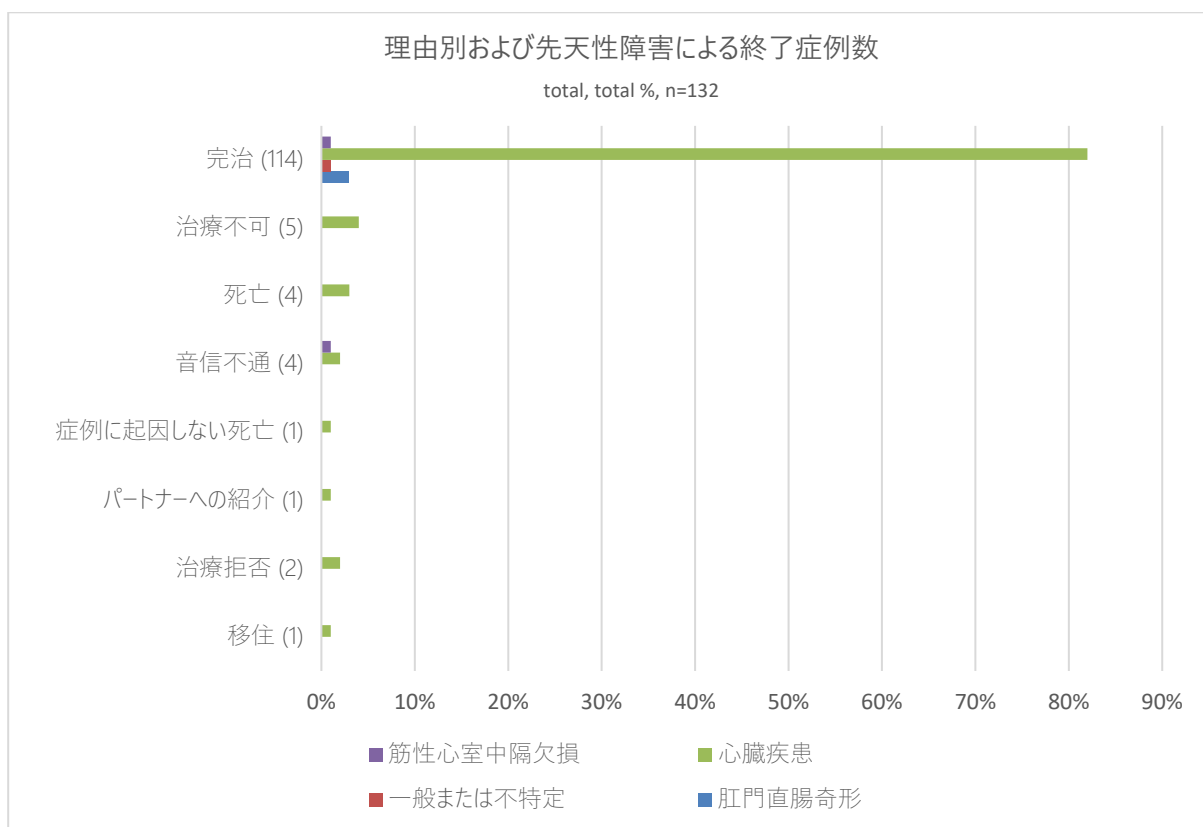

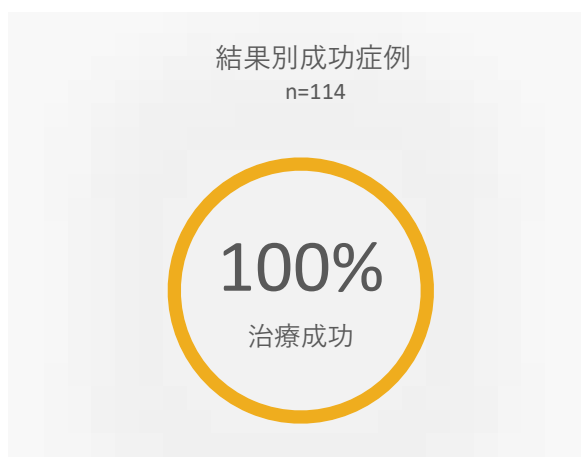

私たちは、成功した症例の結果を「救命」または「生活改善」のいずれかに分類します。この報告期間において、成功した症例はすべて「救命」として完了しています。



メーソート病院で実施されたアウトリーチクリニックに参加する子どもたちとその家族

3. 財務状況

2024年上半期、CMFは合計で863,485米ドルを支出し、その中には4%の管理費が含まれています。

支出の91%は医療費や手術費用に充てられました。食費として2%が使われ、さらに3%が介護者の宿泊費、交通費、その他関連費用に使われました。

4. 事例要約

次ページからは、タイ人スタッフが作成した患者症例管理システムより抜粋した患者レポートを掲載しております。一部英語の内容に不備がございますが、ご理解いただける範囲のものと判断し、原文のまま掲載しております。

この機会をお借りして、皆様の変わらぬご支援と信頼に対して、心から感謝の意を表したいと思います。
将来が不確かな状況に直面しているCMFの患者やその家族にとって非常に重要な時期であり、私たちが共に協力することでさらに多くの子どもたちの人生に大きな影響を与えることができると信じています。

プログラムの拡大に伴い、ラオスでのサービスも拡大していますが、これは命を救うサービスの需要増加によるものであり、予算の増加も伴います。今後も皆様の貴重なご支援に依存できることを心から願っています。
なお、この高額な予算確保に見通しはまだございません。

チェンマイより、2024年8月13日

Child's Dream Foundation



Marc T. Jenni
Founder & Managing Director Operations



Daniel M. Siegfried
Founder & Managing Director Programmes



Child's Dream Foundation

Improving health and education for sustainable development

Patient No: 9975

CASE SUMMARY REPORT

Patient name: Saw Nanda Linn

Sex: Male

Date of birth: 21 May 2016

Hospital Nr: 4158324

Date of submission: 21 January 2023

Date of closure: 19 May 2024

Final diagnosis: Anorectal malformations - Hirschsprung's disease



Pre-treatment



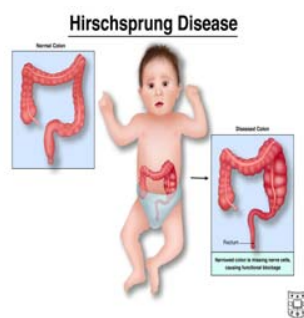

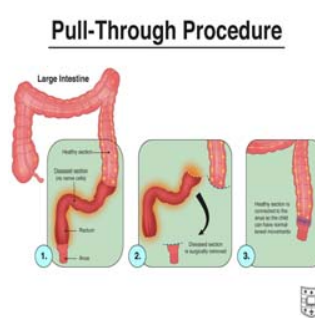

Post-treatment

Pre-treatment profile

Saw Nanda Linn is a six-year-old preschool student who lives with his parents, grandparents, uncle, cousin, and younger sister in Naung Tai Village, Hlaingbwe Township, Karen State, Myanmar. His father and grandfather are hired farmers during the rainy season, and they receive paddy as payment for their work. His aunt, who lives in Bangkok, Thailand, sends some money to his grandparents every month. He was born on May 21, 2016, at Hlaingbwe General Hospital through a normal vaginal delivery. After his birth, his father noticed that his stomach was distended after he was breastfed, and he had difficulty passing stool. He informed the midwife at the hospital, who gave Linn medication that helped him pass stool. Afterwards, he was referred to Hpa-An General Hospital for further investigation, where he was diagnosed with Hirschsprung's disease. The doctors gave him oral medications to help him pass stool before he was discharged. The medications sometimes helped Linn pass stool, but not always. His condition worsened, and he could not pass stool. He was rushed to Hpa-An General Hospital, where the doctor referred him to Yangon General Hospital for further treatment. However, Linn's father took him to Mandalay General Hospital instead because they had heard that the hospital has a charity group that helps with the cost of treatment. He was admitted and discharged several times.

At the beginning of 2021, his parents were told that a doctor was planning to perform surgery on him to fix his small intestine and that the doctor would contact them. Unfortunately, no doctor ever contacted them that year. "All capable doctors ran away after the coup on February 1, 2021, so no one could do the surgery at that hospital," said his father. In June 2022, his father learned that a group of organizations from Thailand called the Backpack Health Worker Team (BPHWT) had come to their village. He then asked their staff to help his son get treatment. He explained to the staff about his son's condition and his financial problems. Afterwards, the staff from BPHWT referred Linn to the Burma Children Medical Fund (BCMF) and Child's Dream for assistance in accessing further treatment.

Post-treatment profile

His father said, "My family is very busy taking care of Linn. We have to look after his hygiene, such as washing his soiled clothes, changing him into a clean pair of clothes, and changing his colostomy bag. We find it hard to work to make money because he needs someone to take care of him. He is shy to go to school because his stools pass through the stomach. He wants to go to school but avoids going there. I felt so happy when I learned that a donor will help my son get treatment. I will never forget the donors' help and their kindness. One day, I hope I will be able to give something back to the donors as my way of saying thanks. I want Linn to become a teacher in our village when he grows up because there are not enough teachers in our village."

Procedures

Date	Treatment information
25 January 2023	First consultation and doctor admitted him to hospital for BE and rectal biopsy. Doctor plan do Duhamel operation.
21 April 2023	S/P.Duhamel operation 25/4/23
10 May 2023	Follow up, doctor startng dilate anus with no 12 BID
22 May 2023	Post op check up, his condition is good. Dilate anus no 13- 18, change every week.
22 July 2023	S/P. colostomy closure 25/7/23.
06 August 2023	Follow uro, doctor plans do VCUG
06 February 2024	Admit for VUCG
04 March 2024	f/u, VUCG result showed normal study.
13 May 2024	PO check up, his condition is fully recovery.

Total cost

Medical cost	USD 5,618.29
Non-medical cost	USD 1,143.42
Administration cost	USD 128.65
Overhead	USD 482.33
Total cost	USD 7,372.69
Estimated cost	USD 4,252.91

Child's Dream Foundation

238/3 Wualai Road, T. Haiya, A. Muang, Chiang Mai 50100, Thailand

Email: info@childsdream.org • Website: www.childsdream.org • Tel. +66 (0) 53 201 811 • Fax +66 (0) 53 201 812



Child's Dream Foundation

Improving health and education for sustainable development

Patient No: 10188

CASE SUMMARY REPORT

Patient name: Olivia Phanmysy

Sex: Female

Date of birth: 26 June 2022

Hospital Nr: 67-000413

Date of submission: 13 November 2023

Date of closure: 30 June 2024

Final diagnosis: Cardiac disorder - Atrial septal defect (ASD)



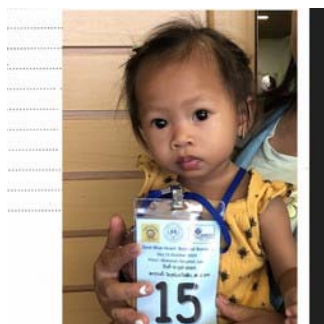

Pre-treatment



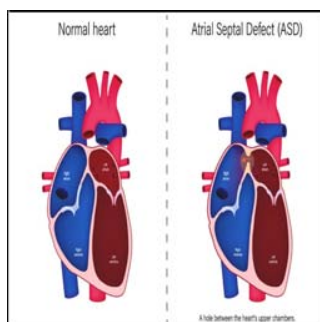

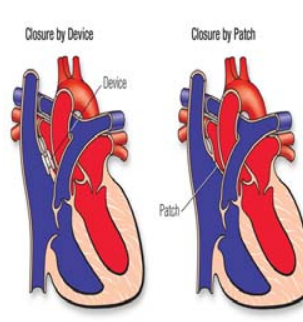

Post-treatment

Pre-treatment profile

Olivia is the first child of her family. Her mother works in a hospital as a patient assistant, and her father works for a company in Luang Prabang. She was born at LFHC with a normal delivery. The doctor suggested that she has a congenital heart defect and that surgery is required when she weighs more than 10 kg.

In October 2023, the LFHC management team became aware of an opportunity to help children with heart defects when a team of Thai heart surgeons, cardiologists, nurses, and support staff decided to bring their program to Laos. This team is from the Paediatric Cardiac Surgery Foundation (PCSF) in Thailand and works closely with and is supported by the INGO Child's Dream Foundation (CDF). They also collaborate with the Thai Red Cross and the Thai embassy in Vientiane.

LFHC's clinicians selected 20 children from the current list with known heart defects, and they traveled to Vientiane. They were all seen and assessed at Mahosot Hospital, Vientiane, in October 2023.

Olivia was diagnosed by the PCSF on that day. The echo showed an ASD, and surgery is required. She will receive surgery at Kasemrad Hospital in Bangkok.

Post-treatment profile

Olivia is a one-year-old with a hole in her heart called an ASD. This condition can cause heart failure and results in poor growth and low energy. The operation was completed on the 8th of January, 2024, and was a success. She returned safe and sound to Luang Prabang and can now live a healthy life.

On June 15, 2024, she met with the PCSF doctor, and an echo was done for post-operative evaluation. The result was good, and her condition is fully recovered. After surgery, she eats well and is able to run more, but at the beginning of the month, she had a slight cough.

Procedures

Date	Treatment information
13 October 2023	The patient was diagnosed by PCSF on 13/10/23 at Mahosot Hospital, Vientiane, Laos. The echo showed ASD and surgery is required. She will receive surgery at the Kasemrad Hospital, BKK.

07 January 2024 S/P Atrial Setal Defect and PDA closures on January 8, 2024.
07 February 2024 PO f/u, her condition is good.
15 June 2024 Post-op check up, her condition is fully recovery

Total cost

Medical cost	USD 4,252.91
Non-medical cost	USD 443.44
Administration cost	USD 0.00
Overhead	USD 328.74
Total cost	USD 5,025.09
Estimated cost	USD 5,103.49



Child's Dream Foundation

Improving health and education for sustainable development

Patient No: 10217

CASE SUMMARY REPORT

Patient name: Ma Su Nadi (BC) **Sex:** Female **Date of birth:** 12 June 2018
Hospital Nr: 66036645 **Date of submission:** 29 November 2023 **Date of closure:** 30 May 2024
Final diagnosis: Cardiac disorder - Tetralogy of fallot (TOF)



Pre-treatment



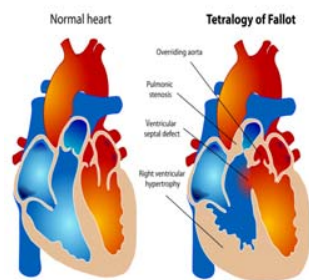

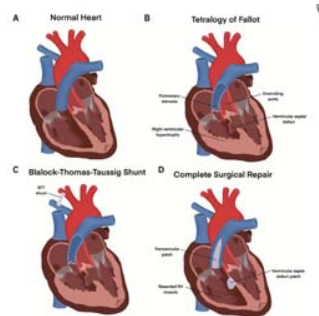

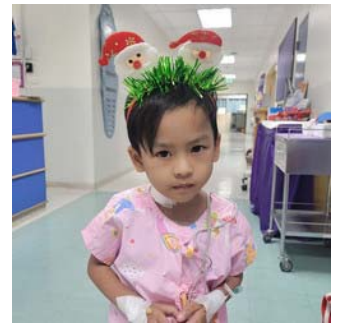

Post-treatment

Pre-treatment profile

Ma Su Nadi is a five-year-old girl who lives with her parents, grandparents, an aunt, and a younger sister in Mandalay City, Myanmar. Their total monthly income is 120,000 kyat (approximately 120 USD), which is enough to cover their monthly expenses, including basic healthcare. She was born at Mandalay General Hospital through a normal delivery. When she was one year old, she started to frequently have fevers and coughs. Her grandfather took her to a local clinic, where they were advised to take her to Mandalay Hospital, but they could not make any trips during the COVID-19 outbreak and the coup.

She was admitted several times to Mandalay Hospital and Parami Hospital due to a high fever, fatigue, and shortness of breath. She received an echocardiogram (echo) and was diagnosed with tetralogy of Fallot (TOF). The doctor told them there was no capacity to perform her surgery locally, and she needed to go to Thailand for the procedure. She and her grandfather arrived in Mae Sot, Thailand, on November 3, 2023. The next day, they went to Mae Sot Hospital for a free echo screening hosted by the Paediatric Cardiac Surgery Foundation (PCSF). Her diagnosis was confirmed, and she will receive surgery at Kasemrad Hospital in Bangkok. BCMF has enrolled her in their program and requested financial support from Child's Dream.

Post-treatment profile

Post-check-up at Mae Sot Hospital on January 13, 2024, with the PCSF team, Ma Su Nadi's condition is good. She needs to take medication and schedule a follow-up appointment at Mae Sot Hospital. She does not need further surgery. Her grandfather said, "On behalf of our family members, we extend our enormous thanks to BCMF, PCSF, and Child's Dream for helping provide life-changing surgery for our child. The 20 days in Bangkok were a good experience that changed her life. We could not afford the medical and transportation costs in Thailand. We were living hopelessly in Myanmar, troubled by Ma Su Nadi's sickness. In our experience, a baby born with dark-blue nails and lips would die within a few years. It was unbelievable that Ma Su Nadi could survive and turn pink like a normal child after surgery. Now she has more energy, is playful, smiles, and likes to go to school. After surgery, she no longer has respiratory infections. We will take care of her as best we can, and hopefully, she will attend school and get a job in the future."

Procedures

Date	Treatment information
04 November 2023	S/P diagnosed @ mae sot on November, 4 2023
03 December 2023	S/P Tetralogy of Fallot total correction Pulmonary Repaired on December 4, 2023 , coil embolization on December 14, 2023

30 November 2023

13 January 2024

S/P Cardiac Computed Tomography Angiography on November 30, 2023

Post check up in Mae Sot Hospital on January 13, 2024. Her condition is good. She needs to take medication and needs to schedule for follow up in Mae Sot Hospital. She does not need for further surgical so CMF closed her cause.

Total cost

Medical cost	USD 11,007.49
Non-medical cost	USD 226.03
Administration cost	USD 0.00
Overhead	USD 786.35
Total cost	USD 12,019.86
Estimated cost	USD 9,923.45